

Assessment of MRI Findings in Seizure Patients

Eram Fatima

Assistant Professor, Department of Radiodiagnosis, Career Institute of Medical Sciences and Hospital, Ghailla, Lucknow, Uttar Pradesh, India.

ABSTRACT

Background: A "seizure" is a paroxysmal alteration of neurologic function caused by the excessive, hypersynchronous discharge of neurons in the brain. Clinical evaluation is guided by the history and physical examination of the patient. Hence; the present study was undertake for assessing the Magnetic resonance imaging (MRI) findings in seizure patients.

Materials & Methods: A total of 20 patients with history of seizure were enrolled in the present study. Complete demographic details and clinical details of all the patients were obtained. MRI was done in all the patients and findings were analyzed by experienced radiologists. All the results were recorded in Microsoft excel sheet and were analyzed by SPSS software.

Results: Infarct with gliosis was found to be present in 15 percent of the patients. Tuberculoma and cerebral atrophy was found to be present in 1 patient each. While correlating the MRI findings in seizure patients divided on the basis of age and gender, non-significant results were obtained.

Conclusion: Seizure patients and their assessment is a common problem in clinical practice. Hence; magnetic resonance imaging plays a significant role in the evaluation of these patients.

Key words: Magnetic Resonance Imaging, Seizure.

*Correspondence to:

Dr. Eram Fatima,

Assistant Professor,

Department of Radiodiagnosis,

Career Institute of Medical Sciences and Hospital,

Ghailla, Lucknow, Uttar Pradesh, India.

Article History:

Received: 27-09-2019, Revised: 25-10-2019, Accepted: 21-11-2019

Access this article online				
Website: www.ijmrp.com	Quick Response code			
DOI: 10.21276/ijmrp.2019.5.6.030				

INTRODUCTION

A "seizure" is a paroxysmal alteration of neurologic function caused by the excessive, hypersynchronous discharge of neurons in the brain. "Epileptic seizure" is used to distinguish a seizure caused by abnormal neuronal firing from a nonepileptic event, such as a psychogenic seizure. "Epilepsy" is the condition of recurrent, unprovoked seizures. Epilepsy has numerous causes, each reflecting underlying brain dysfunction. A seizure provoked by a reversible insult (e.g., fever, hypoglycemia) does not fall under the definition of epilepsy because it is a short-lived secondary condition, not a chronic state. 1-3 Clinical evaluations are guided by the history and physical examination of the patient. Typically laboratory work including electrolytes is obtained. Imaging is often obtained and is of higher yield based on historical factors or focal findings on the neurologic examination. Persistent alteration of consciousness will dictate additional testing such as neuroimaging and other serologic tests. If nonconvulsive status epilepticus is a consideration, arrangements for neurologic consultation and EEG should be made.4-6 Hence; the present study was undertake for assessing the Magnetic resonance imaging (MRI) findings in seizure patients.

MATERIALS & METHODS

The present study was conducted in the Department of Radiodiagnosis, Career Institute of Medical Sciences and Hospital, Ghailla, Lucknow, Uttar Pradesh (India) and it included assessment of MRI findings in seizure patients. Ethical clearance was obtained from institutional ethical committee and written consent was obtained from all the patients after explaining in detail the entire research protocol. A total of 20 patients with history of seizure were enrolled in the present study.

Inclusion Criteria

- Seizure patients selected on the basis of clinical data,
- Patients who presented with seizures,
- Patients who gave informed consent

Complete demographic details and clinical details of all the patients were obtained. MRI was done in all the patients and findings were analyzed by experienced radiologists. All the results were recorded in Microsoft excel sheet and were analyzed by SPSS software. Chi- square test was used for assessment of level of significance.

Table 1: Demographic distribution

Parameter		Number of Patients	Percentage of Patients
Age group (years)	Less than 30	3	15
	30 to 50	8	40
	More than 50	9	45
Gender	Males	12	60
	Females	8	40
Residence	Rural	5	25
	Urban	15	75

Table 2: MRI findings

MR Diagnosis	Number of Patients	Percentage of Patients	
Normal findings	15	75	
Infarct with gliosis	3	15	
Tuberculoma	1	5	
Cerebral atrophy	1	5	
Total	20	100	

Table 3: Correlation of MRI findings with age and gender

Parameter		MRI findings				p- value	
		Normal findings	Infarct with gliosis	Tuberculoma	Cerebral atrophy		
Age gi	roup	Less than 30	2	1	0	0	0.12
(years)		30 to 50	6	1	1	0	
		More than 50	7	1	0	1	
Gender Males Female	Males	9	2	0	1	0.88	
	Females	6	1	1	0		

Graph 1: Correlation of MRI findings with age and gender

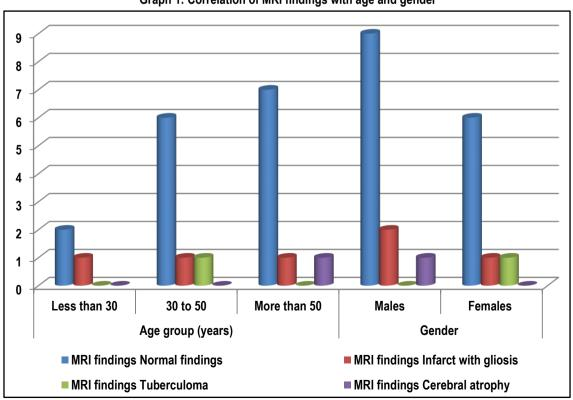

RESULTS

In the present study, a total of 20 patients with history of seizure were enrolled. Mean age of the patients of the present study was found to be 53.5 years. 45 percent of the patients belonged to the age group of more than 50 years. 40 percent of the patients belonged to the age group of 30 to 50 years. 60 percent of the patients were males while the remaining were females. 75 percent of the patients were of urban residence while the remaining were of rural residence.

In the present study, infarct with gliosis was found to be present in 15 percent of the patients. Tuberculoma and cerebral atrophy was found to be present in 1 patient each. While correlating the MRI findings in seizure patients divided on the basis of age and gender, non-significant results were obtained.

DISCUSSION

Paroxysmal spells might represent events stemming from the central nervous system, cardiac activity, psychiatric causes, and others. Convulsive concussion, convulsive syncope, rigors, movement disorders, sleep-related events, and non-non-epileptic spells or pseudoseizures are all in the differential diagnosis of an event. Epileptic seizures constitute one type of paroxysmal event.⁷ Seizures may be either provoked or unprovoked. Provoked seizures may result from electrolyte disorders, toxins, head injury, infectious processes, vascular anomalies, tumors or other mass lesions, and many other causes. Unprovoked seizures by definition occur in the absence of provocative causes or more than seven days after an acute injury or insult such as stroke or brain hemorrhage.8 Epilepsy by definition is a condition of recurrent unprovoked seizures. Determining whether a first seizure or recurrent seizures are provoked or unprovoked is fundamentally important for diagnosis and treatment. Neuroimaging is central to the evaluation of patients with first-onset seizure, especially in the identification of structural brain lesions that can serve as epileptogenic foci, and that might be surgically resectable if the patient becomes refractory to medical treatment.9 Hence; the present study was undertake for assessing the MRI findings in seizure patients.

In the present study, a total of 20 patients with history of seizure were enrolled. Mean age of the patients of the present study was found to be 53.5 years. 45 percent of the patients belonged to the age group of more than 50 years. 40 percent of the patients belonged to the age group of 30 to 50 years. 60 percent of the patients were males while the remaining were females. 75 percent of the patients were of urban residence while the remaining was of rural residence. A proper MRI investigation of patients with focal epilepsy requires the use of specific protocols, selected based on identification of the region of onset by clinical and EEG findings. For practical purposes, focal epilepsy can be divided into mesial temporal-lobe epilepsy (MTLE) and neocortical epilepsy. This distinction is due to the relative specificity and consistency of clinical, MRI, and pathologic findings (most frequently hippocampal sclerosis: HS) observed in MTLE compared to neocortical epilepsies. The clinical manifestations and EEG changes in neocortical epilepsy are varied, and the pathologic substrate involved in its genesis comprises a broader range of etiologies.9, 10 Ho K et al correlated the results of neuroimaging (CT brain, MRI brain, or both) in 1,013 adults with first-ever unprovoked seizure with clinical features and seizure outcome. Epileptogenic lesions were identified in 29%. Of patients with a normal CT who also had MRI, 12% had an epileptogenic lesion on MRI, the strongest independent predictor of which was a focal abnormality on EEG. Patients with an epileptogenic lesion had a higher risk of seizure recurrence, including when this was only evident on MRI.¹⁰

In the present study, infarct with gliosis was found to be present in 15 percent of the patients. Tuberculoma and cerebral atrophy was found to be present in 1 patient each. While correlating the MRI findings in seizure patients divided on the basis of age and gender, non-significant results were obtained. Ponnatapura J et al evaluated the diagnostic efficacy of standard MRI in the diagnostic yield with the addition of dedicated seizure protocol, and compared the diagnostic yields of MRI and electroencephalogram (EEG) individually and in combination. This was a prospective study of 129 consecutive patients who presented with new-onset seizures over an 18-month period. The MRI scans performed on 1.5T were reviewed for their diagnostic yield and their association with abnormal electrical activity on EEG. Chi-square test of significance (P < 0.05) was used to test for the difference in proportion. MRI detected potentially epileptogenic lesions in 59 patients (47%). The frequency of epileptogenic lesions was highest in patients who had focal-onset seizures (81%). The most common lesion type was infection and inflammation (28%), with neurocysticercosis being the most common, followed by mesial temporal sclerosis, ischemia, and tumor. About 37% of epileptogenic lesions were missed by standard protocol, which were detected on a dedicated seizure protocol MRI. The diagnostic yield of EEG was 31%. Abnormal MRI and EEG were concordant in 18% of patients, with EEG being normal in 37% of patients with epileptogenic lesions. MRI detects epileptogenic lesions in almost one half who presented with new-onset seizures and of these, more than third of them were detected using a "dedicated seizure protocol." While almost 50% with seizures will have a cause identified on MRI, the sensitivity can be substantially improved by utilizing a dedicated seizure protocol.¹¹

CONCLUSION

The Present study concluded that seizure patients and their assessment is a common problem in clinical practice. Hence; magnetic resonance imaging plays a significant role in the evaluation of these patients.

REFERENCES

- 1. Shorvon SD, Andermann F, Guerrini R. (ed.). The causes of epilepsy. 2011. Cambridge University Press, Cambridge.
- 2. Hantus S. Epilepsy Emergencies. Continuum (Minneap Minn). 2016 Feb;22(1 Epilepsy):173-90.
- 3. Blumcke I, Aronica E, Urbach H, et al. A neuropathology-based approach to epilepsy surgery in brain tumors and proposal for a new terminology use for long-term epilepsy-associated brain tumors. Acta Neuropathol. 2014;128(1):39–54.
- 4. Trinka E, Cock H, Hesdorffer D, Rossetti AO, Scheffer IE, Shinnar S, Shorvon S, Lowenstein DH. A definition and classification of status epilepticus--Report of the ILAE Task Force on Classification of Status Epilepticus. Epilepsia. 2015 Oct;56(10):1515-23.
- 5. Gok B, Jallo G, Hayeri R, et al. The evaluation of FDG-PET imaging for epileptogenic focus localization in patients with MRI

positive and MRI negative temporal lobe epilepsy. Neuroradiology. 2013:55:541–50.

- 6. Hasler G, Bonwetsch R, Giovacchini G, et al. 5-HT (1A) Receptor binding in temporal lobe epilepsy patients with and without major depression. Biol Psychiatry. 2007;62:1258–64.
- 7. Claassen J, Riviello JJ, Silbergleit R. Emergency Neurological Life Support: Status Epilepticus. Neurocrit Care. 2015 Dec;23 Suppl 2:S136-42.
- 8. Silbergleit R, Durkalski V, Lowenstein D, Conwit R, Pancioli A, Palesch Y, Barsan W., NETT Investigators. Intramuscular versus intravenous therapy for prehospital status epilepticus. N. Engl. J. Med. 2012 Feb 16;366(7):591-600.
- 9. Blumenfeld H, Varghese GI, Purcaro MJ, et al. Cortical and subcortical networks in human secondarily generalized tonic-clonic seizures. Brain. 2009;132(Pt 4):999–1012.
- 10. Ho K, Lawn N, Bynevelt M et al. Neuroimaging of first-ever seizure. Neurol Clin Pract. 2013 Oct; 3(5): 398–403.

11. Ponnatapura J, Vemanna S, Ballal S, Singla A. Utility of Magnetic Resonance Imaging Brain Epilepsy Protocol in New-Onset Seizures: How is it Different in Developing Countries? J Clin Imaging Sci. 2018; 8: 43.

Source of Support: Nil. Conflict of Interest: None Declared.

Copyright: © the author(s) and publisher. IJMRP is an official publication of Ibn Sina Academy of Medieval Medicine & Sciences, registered in 2001 under Indian Trusts Act, 1882. This is an open access article distributed under the terms of the Creative Commons Attribution Non-commercial License, which permits unrestricted non-commercial use, distribution, and reproduction in any medium, provided the original work is properly cited.

Cite this article as: Eram Fatima. Assessment of MRI Findings in Seizure Patients. Int J Med Res Prof. 2019 Nov; 5(6):129-32. DOI:10.21276/ijmrp.2019.5.6.030